

Aesthetic Dentistry Photo Series

Supplement to AACD Series:

Full portrait

Full occlusion - front, right, left



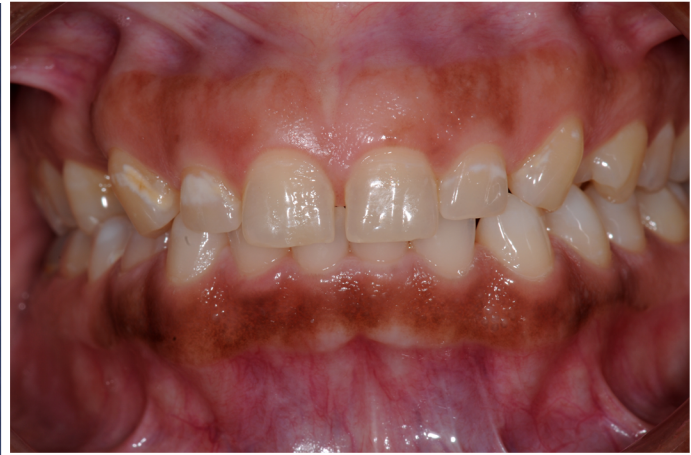

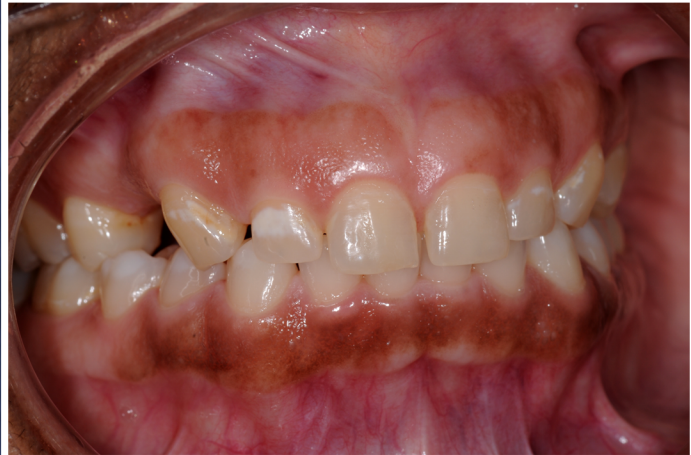

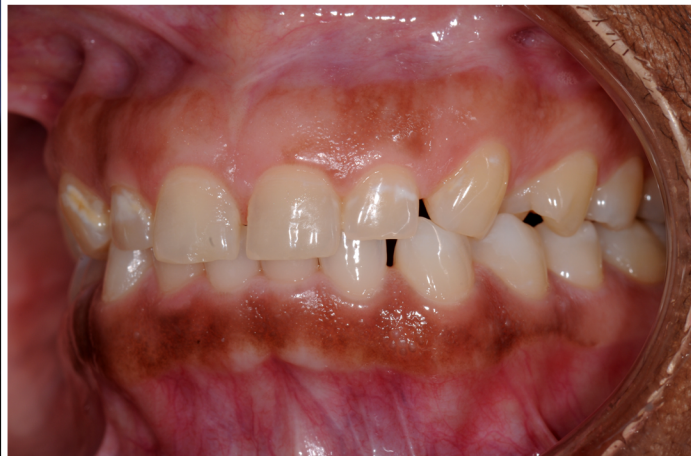

Joe D Griffin Jr DMD

